Pathology Section

Immunohistochemical Profile and Morphology in Triple – Negative Breast Cancers

CHANDRIKA RAO, JAYAPRAKASH SHETTY, KISHAN PRASAD HL

ABSTRACT

Background and Purpose: Triple Negative Breast Cancer (TNBC) is defined by a lack of expression of the steroid hormone receptors (oestrogen and progesterone), and the human epidermal growth factor receptor-2 (HER-2). It is characterized by distinct molecular, histological and clinical features. It is a high risk breast cancer that lacks the benefit of a specific therapy.

Our study was aimed at pathologically illustrating triple-negative breast carcinoma and at evaluating the expression of the Epidermal Growth Factor Receptor (EGFR) ,cytokeratin 5/6 (CK 5/6) and Ki-67 among triple-negative breast cancer cases. Further, we aimed to probe whether triple-negative phenotype could be a surrogate marker for the basal phenotype and to correlate the expression of the basal markers (CK 5/6 and EGFR) with the clinico-pathological prognostic parameters.

Methods: The expression of EGFR, CK 5/6 and Ki-67 were studied by immunohistochemistry (IHC) in 50 triple-negative breast cancer cases.

Statistical Analysis: A statistical analysis was implemented by using the SPSS version 20.0. The Chi-square test was conducted to assess the relationship between the immunohistochemical markers and other variables. The Fischer exact test was used when the expected cell counts were less than 5.

Results: The women with triple-negative breast cancer were younger, with the adverse pathological characteristics of a high tumour grade, tumour necrosis, frequent nodal metastases and high proliferation. 37 (74%) of the 50 triple-negative breast carcinomas showed the expression of the basal markers (EGFR and /or CK 5/6). We observed a statistically significant association between the basal marker expression and the presence of tumour necrosis.

Conclusion: The triple-negative breast cancers in our population harbour adverse pathobiological features and a five marker immunohistochemical panel can be reliably used to define the basal-like cancers. The "Triple-negative" status cannot be used as a surrogate for the "basal marker expression".

Key words: Breast cancer, Triple-negative, Basal-like, EGFR, CK 5/6

INTRODUCTION

Breast cancer is the most commonly occurring female cancer and the leading cause of cancer deaths worldwide. Breast cancer is a heterogeneous disease and it encompasses a variety of entities with distinct morphological appearances and clinical behaviours. In recent years, it has become evident that this diversity is the result of genetic alterations [1]. The analysis of gene expression data has suggested that breast cancers can be divided into molecular subtypes which have distinct clinical features, with markedly differing prognoses and clinical outcomes [2]. These subtypes consist of two ER positive types (Luminal A and Luminal B), and three ER negative types (HER-2 expressing, basal-like and normal breast-like).

Triple-negative breast cancers are a group of primary breast cancers which lack the expressions of the oestrogen receptor (ER), the progesterone receptor (PR) and HER-2. Although the triple-negative phenotype has been considered as sufficient to identify the 'basal-like' tumours, increasing evidence has shown that the terms 'basal-like' and 'triple-negative' are not synonymous [1].

The basal-like tumours typically show low expressions of ER and HER-2, and they exhibit high expressions of the genes which are characteristic of the basal epithelial cell layer. The basal-like tumours have been associated with poor clinical outcomes [2].

Neilsen et al., proposed an immunohistochemical (IHC) panel which comprised of ER, EGFR, HER-2 and CK 5/6, which could identify the breast carcinomas with a basal – like phenotype which was the same as was defined by cDNA microarrays [3,4].

This study has illustrated the clinico pathological characteristics and the immunohistochemical expressions of 50 female patients with triple-negative breast cancer.

MATERIALS AND METHODS

The study sample: A total 50 female patients with triple-negative primary invasive breast carcinoma were selected, based on the ER, PR and the HER-2 negativities and they underwent modified radical mastectomies. The samples were received in the Department of Pathology of the K S Hegde Medical Academy, Mangalore, India. Detailed histories were taken from each of them and clinical examinations were done after taking their informed consents. The study was approved by the institutional ethical committee. The specimens were processed and fixed in 10% formalin. They were examined grossly according to the standard guidelines [5]. 4 – 5µm thick, formalin fixed and paraffin embedded sections were stained with the haematoxylin and eosin stain. The tumours were classified and graded according to the WHO and the Nottingham modification of the Scarff – Bloom – Richardson system. The pathological variables were evaluated. The tissue sections were used for all the

immunohistochemical analyses (ER, PR and HER-2). The antibody clones which were used were: those for the oestrogen receptor (ID5 Biogenex), the progesterone receptor (PR 88 Biogenex) and HER – 2(EP1045Y Biogenex). The ER and PR scores were based on the proportions and the intensities of the stained nuclei [5,6]. The HER – 2 score was based on the intensities and the proportions of the cells which showed membrane staining [5,7]. 50 cases with the triple negative phenotype were assessed for the expressions of EGFR, CK 5/6 and Ki-67.

The antibody clones which were used were: EGFR (18C9NOVO, DAKO), CK 5/6 (D5/16B4, DAKO) and Ki – 67 (MIB – 1, DAKO). Cytokeratin 5/6 was scored as positive if any weak or strong cytoplasmic and /or membranous invasive carcinoma cell staining was observed [8].

EGFR was scored as positive if more than 1% of the tumour cells showed membrane reactivities which were above the background [8]. The Ki – 67 positivity was quantified as the percentage of the positive nuclear staining of the tumour cells. 10% was the cut off for the active proliferation [9].

STATISTICAL ANALYSIS

The data were entered and analysed by using SPSS. The frequencies and the percentages of all the variables were computed. The Chi – square (χ^2) test was used to compare the association of the expressions of EGFR and CK5/6 and the macroscopic and the microscopic characteristics of the tumours. The results were considered as statistically significant if the p value was <0.05.

RESULTS

A total of 50 cases of infiltrating breast carcinomas of the triple negative phenotype were included. The tumour characteristics of the triple negative breast tumours have been presented in [Table/Fig-1].

The mean and the median ages were 46.8 and 46.0 years respectively (range 37 – 58 years). Infiltrating ductal carcinoma of no special type was the predominant histopathological type (44 of 50, 88%). In a majority of the patients, the tumour size was between 2.1 to 5cm (34 of 50, 68%). The histopathological evaluation showed a large proportion of patients with poorly differentiated high grade tumours (38 of the 50 patients, 76%), tumour necrosis in 56% patients (28 of the 50 patients) and ductal carcinoma in situ in 42% patients (21 of the 50 patients). Pushing tumour margins, lymphocytic infiltrates and lymphovascular invasions were observed in 28 of the 50 patients, (56%) in 22 of the 50 patients, (44%) and in 10 of the 50 patients (20%) respectively. Lymph node metastases were noted in 37 of the 50 patients, (74% tumours). More than a 10% nuclear staining for Ki-67 was seen in 32 of the 50 patients (64% tumours) [Table/Fig-2].

The frequency of the basal marker expression was assessed. Out of the 50 triple negative breast cancers, 37 (74%) are positive for CK 5/6 and or /EGFR. 13 (26%) cases were neither positive for EGFR nor for CK 5/6 [Table/Fig-3] [Table/Fig-4 and 5].

We studied the association between the basal marker expression and the clinicopathological prognostic parameters [Table/Fig-6, 7 and 8]. A significant positive association was observed between the tumour necrosis and the basal marker expression. A majority of the tumours were of the histological grade 3 (28 of the 37 patients, 75.6%), with lymph node metastases in 25 of the 37 patients and with high proliferation rates (24 of the 37 patients, 64.8%).

Clinicopathological variables	Frequency (percentage) N=50				
Age (years)					
Mean	46.8				
Median	46.0				
Tumor size (cm)					
0-2	5 (10)				
2.1 – 5	34 (68)				
>5	11 (22)				
Histopathological diagnosis	,				
IDC NST	44 (88)				
Medullary carcinoma	5 (10)				
Metaplastic carcinoma	1 (2)				
Tumor necrosis					
Present	28 (56)				
Absent	22 (44)				
DCIS					
Present	21 (42)				
Absent	29 (58)				
Tumor grade					
I	0				
II	12 (24)				
III	38 (76)				
Pushing margin					
Present	28 (56)				
Absent	22 (44)				
Lymphocytic infiltrate					
Present	22 (44)				
Absent	28 (56)				
LV invasion					
Present	10 (20)				
Absent	40 (80)				
Lymph node metasatases					
Absent	13 (26)				
1-3	20 (40)				
4 and above	17 (34)				
Ki-67	,				
>10%	32 (64)				
<10%	18 (36)				

[Table/Fig-1]: Clinicopathological characteristics of Triple-negative breast cancer (ER negative, PR negative and HER-2 negative)

Abbreviations – IDC NST – Infiltrating ductal carcinoma no special type DCIS – Ductal carcinoma in situ LV invasion – lymphovascular invasion.

DISCUSSION

The triple – negative phenotype of breast cancer has been reported to have different incidences amongst different ethnic groups, with a lower disease-free survival, a higher predisposition to form visceral metastases and poorer outcomes as compared to the other subtypes of breast cancer [10].

In the present study, the triple-negative breast cancer correlated significantly with a younger age at diagnosis and a higher histological grade, which correlated with the results which were obtained by Dent et al 2007, Rakha et al., Reis-Filho et al., and Thike et al., [11-14]. A majority of the triple – negative breast cancers are high grade invasive ductal carcinomas of no special type, and the remaining are

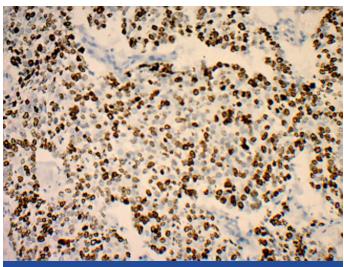

[Table/Fig-2]: 80% nuclear staining for proliferation marker Ki-67 (original magnification x 400)

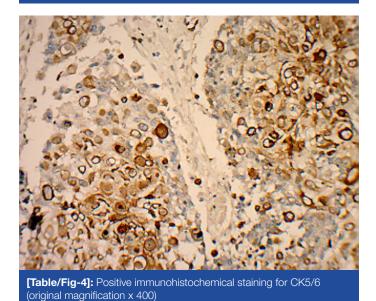

medullary carcinomas and metaplastic carcinomas, thus suggesting that the triple negativity can occur in all the histological subtypes of breast cancers, with possible implications on their pathogeneses,

progressions and prognoses [13,14].

In the current study, necrosis was an important morphological factor in the triple negative breast cancer. We observed necrosis (focal/comedo) in a large number of tumours. Thike et al., observed frequent necrosis in their study [14]. There was no positive association with the pushing margins, the presence of lymphocytic infiltrates and the lymphovascular invasion. The presence of intratumoural lymphocytes is an independent prognostic indicator for an improved patient survival in TNBC [15,16].

Immunohistochemical panel	Frequency (percentage) N = 50
CK 5/6 + EGFR +	15(30)
CK 5/6 + EGFR -	5 (10)
CK 5/6 – EGFR +	17(24)
CK 5/6 – EGFR -	13(26)

[Table/Fig-3]: Summary of immunohistochemical results for basal markers

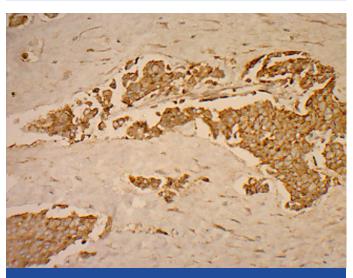

[Table/Fig-5]: Positive immunohistochemical staining for EGFR (original magnification x 200)

There are conflicting results on the prevalence of lymph node metastases at the time of the diagnosis in the patients with TNBC. In our study, the TNBCs included higher rates of node –positive cases, which was in aggreement with the findings of Rakha et al., and Carey et al., [12,17]. Some series had results which were different from ours [18]. Unlike the findings of Thike et al., who found a relationship between the tumour size and the nodal metastasis, our cases showed a decreasing incidence of the axillary lymph node metastasis with the enlarging tumour sizes. Similar results were obtained by Dent et al., [11].

Ki – 67, a proliferation marker, is an independent predictive and a prognostic factor. A majority of the TNBCs in our study showed more than a 10% nuclear staining for Ki – 67. The cases with high Ki – 67 expressions respond better to the chemotherapy, with a poor prognosis [9]. TNBCs are associated with higher expressions of Ki – 67 and a poor survival [9].

We examined the expressions of EGFR and CK5/6 by immunohistochemistry. In a majority of the triple negative breast tumours, we found the expression of at least of one of the markers, EGFR and /or CK 5/6. (74%) Our results were consistent with those

	CK 5/6 and /or EGFR		EGFR		CK 5/6		
Prognostic parameters	positive	negative	positive	negative	positive	negative	p value
Age (years)							
<40	5	1	3	3	2	4	>0.05
41 – 50	22	9	21	10	13	18	
>50	10	3	8	5	5	8	
Tumor size (cm)							
0 – 2	3	2	2	3	3	2	>0.05
>2	34	11	15	30	29	16	

[Table/Fig-6]: Association between basal marker expression and prognostic parameters (age and tumor size)

Prognostic parameters	ers CK 5/6 and /or EGFR		EGFR		CK 5/6		p value
	positive	negative	positive	negative	positive	negative	
Necrosis							
Present	21	1	18	4	16	6	0.002*
Absent	16	12	14	14	4	24	
Tumor grade							
I	0	0	0	0	0	0	>0.05
II	9	3	9	2	4	8	
III	28	10	23	15	16	22	
Pushing margin							
Present	21	7	18	10	12	16	>0.05
Absent	16	6	10	8	8	14	
Lymphocytic infiltrate							
Present	17	5	12	10	12	10	>0.05
Absent	20	8	20	8	8	20	
Ki – 67							
>10%	24	8	18	12	14	16	>0.05
<10%	13	5	14	6	6	14	

[Table/Fig-7]: Association between basal marker expression and prognostic parameters (necrosis, tumor grade, pushing margin, lymphocytic infiltrate and Ki-67 expression)

*p value significant

Prognostic parameters	CK 5/6 and /EGFR		EGFR		CK 5/6		p value
	positive	negative	positive	negative	positive	negative	
Histopathological type							
IDC NST	31	13	29	15	16	28	>0.05
Medullary	5	0	2	3	4	1	
Metaplastic	1	0	1	0	0	1	
Lymph node metastases							
Absent	12	1	10	3	8	5	>0.05
1-3	14	6	12	8	5	15	
4 and above	11	6	10	7	7	10	

[Table/Fig-8]: Association between basal marker expression and prognostic parameters (histopathological type and lymph node metastases)

of previous studies [12,19, 20]. This suggested that the TNBCs were heterogeneous in nature. The individual basal marker, namely EGFR, was expressed in more than half of the triplenegative tumours(64%), which was consistent with the earlier reports [3,21] and CK 5/6 was expressed by more than quarter of the triple negative tumours (40%), which was less as compared to that in earlier studies [3,21]. Our observations imply a large overlap between the "triple negativity" and the "basalness". Similar findings were reported by Rakha et al., and Choccalingham et al., [8,12]. The term, "core basal phenotype" has been used to define a clinically relevant subtype of breast cancer – that is, a tumour that has a triple negative status but which also expres-ses CK5/6, EGFR, or both and which may have a worse outcome than the breast cancers that are negative for all these markers [22].

A large number of patients who showed the basal marker expression were in the age group of 41 to 50 years, with tumour sizes of more than 2cm. A significant positive association was noted between the presence of the tumour necrosis and the basal marker expression, which has not yet been documented till date [23]. A majority of the tumours with the basal marker expression were poorly differentiated high grade tumours with pushing margins, tumour lymphocytic infiltrates, lymph node metastases and high proliferation rates, which was consistent with the findings

of earlier studies [12,14]. Studies have shown that the basal-like subtype was associated with poor clinical outcomes [2].

Chemotherapy is currently the mainstay of the systemic medical treatment for TNBC. 17-58% of the patients with triple-negative breast cancers have been shown to have a pathological complete response after the anthracycline + taxane based neoadjuvant chemotherapy [1]. The overexpression of EGFR is more common in the TNBCs than in other subtypes of breast cancer, and the use of the monoclonal antibody, cetuximab, which is targeted against EGFR, is being further studied in combination with carboplatin [22].

Our study contributes to the growing body of evidence which suggests that the clinical behaviours and the metastatic patterns of the basal-like breast cancers in a triple-negative subgroup are different from those of the non basal-like breast carcinomas.

In conclusion, the term, 'Triple-Negative Breast Cancer' encompasses a heterogeneous group of tumours that possess distinctive pathological and clinical features. Although, a significant overlap was observed between the triple-negative breast cancer and basal-like breast carcinoma, the "triple negativity" should not be used as a surrogate marker for the basal-like breast cancers. By adding, CK 5/6 and EGFR as the positive markers to the triple negative phenotype, a significantly worse outcome group can be identified

among the triple-negative cases. A majority of the "triple negative" patients have tumours of the basal subtype with EGFR expression. The basal phenotypes have more aggressive pathological features than the non-basal phenotypes. Elucidating the molecular basis behind the necrosis in basal-like breast cancers could lead to the discovery of therapeutic agents. This subgroup of breast carcinomas could potentially benefit the most from the novel EGFR-targeted therapeutic strategies [24].

REFERENCES

- [1] Badve S, Dabbas DJ, Schnitt SJ, Baehner FL, Decker T, Eusebi V et al. Basal-like and triple-negative breast cancers: a critical review with an emphasis on the implications for pathologists and oncologists. Mod Pathol. 2011;24:157-67.
- [2] Munjal K, Ambaye A, Evans MF, Mitchell J, Nandedkar S, Cooper K. Immunohistochemical analysis of ER, PR, HER2 and CK 5/6 in Infiltrative breast carcinomas in Indian patients. Asian Pac J Cancer Prev. 2009;10:773-8.
- [3] Nielsen TO, Hsu FD, Jensen K, Cheang M, Karaca G, Hu Z et al. Immunohistochemical and clinical characterization of the basal-like subtype of invasive breast carcinoma. *Clin Cancer Res.* 2004;10: 5367-74.
- [4] Bertucci F, Finetti P, Cervera N, Esterni B, Hermitte F, Viens P et al. How basal are triple-negative breast cancers? Int J Cancer. 2008;123: 236-40.
- [5] Lester SC, Bose S, Chen YY, Connolly JL, de Baca ME, Fitzgibbons PL et al. Protocol for the examination of specimens with invasive carcinoma of the breast. Arch Pathol Lab Med. 2009;133:1515-38.
- [6] Hammond ME, Hayes DF, Dowsett M, Allred DC, Hagerty KL, Badve S et al. American society of clinical oncology/college of American pathologists guideline recommendations for immunohistochemical testing of estrogen and progesterone receptors in breast cancer. Arch Pathol Lab Med. 2010;134:907-22.
- [7] Gutierrez C, Schiff R. HER2 Biology, detection, and clinical implications. *Arch Pathol Lab Med.* 2011;135:55-62.
- [8] Choccalingam C, Rao L, Rao S. Clinico-pathological characteristics of triple negative and non triple negative high grade breast carcinomas with and without basal marker (CK5/6 and EGFR) expression at a rural tertiary hospital in India. *Breast cancer (Auckl)*. 2012;6:21-9.
- [9] Keam B, Im S, Lee K, Han S, Oh D, Kim J et al. Ki-67 can be used for further classification of triple-negatvie breast cancer into two subtypes with different response and prognosis. *Breast Cancer Research*. 2011; 13:R22.

- [10] Tan GH, Taib NA, Choo WY, Teo SH, Yip CH. Clinical characteristics of Triple-negative breast cancer: Experience in an Asian developing country. Asian Pac J Cancer Prev. 2009;10:395-8.
- [11] Dent R, Trudeau M, Pritchand KI, Hanna WM, Khan HK, Sawka CA et al. Triple-negative breast cancer: Clinical features and pattern of recurrence. *Clin Cancer Res.* 2007;13:4429-34.
- [12] Rakha EA, El-Sayed ME, Green AR, Lee AH Robertson JF, Ellis IO. Prognostic markers in Triple negative breast cancer. Cancer 2007;109:25-32.
- [13] Reis-Filho JS, Tutt AN. Triple negative tumours: a critical review. Histopatholgy 2008;52:108-18.
- [14] AA Thike, Cheok Py, Jara-Lazaro AR, Tan B, Tan P, Tan PH. Triple-negative breast cancer: clinicopathological characteristics and relationship with basal-like breast cancer. *Modern Pathol.* 2010;23:123-33.
- [15] Liu S, Lachapelle J, Leug S, Gao D, Foulkes WD, Neilsen TO. CD8+ lymphocytic infiltration is an independent favorable prognostic indicator in basal-like breast cancer. Breast cancer Res. 2012;14:R48.
- [16] Mouawad R, Spano JP, Khayat D. Lymphocytic infiltration in breast cancer: A key prognostic factor that should not be ignored. J Clin Oncol. 2011;29:1935-6.
- [17] Carey LA, Perou CM, Livasy CA, Dressler LG, Cowan D, Conway K et al. Race, breast cancer subtypes, and survival in the Carolina breast cancer study. *JAMA*. 2006;295:2492-502.
- [18] Fulford LG, Reis-Filho JS, Ryder K, Jones C, Gillett CE, Hanby A et al. Basal-like grade III invasive ductal carcinoma of the breast: patterns of metastasis and longterm survival. *Breast cancer Res.* 2007;9:R4.
- [19] Popovska SL, Ooi A, Ivanov IN, Ivanova NG, Dineva TB. Triple-negative breast cancer does not fully overlap with "Basal-like" molecular profile – A morphological and immunohistochemical study. *J Biomed Clin Res.* 2010;3:45-50.
- [20] Thike AA, Iqbal J, Cheok PY, Chong AP, Tse GM, Tan B et al. Triple negative breast cancer: Outcome correlation with immunohistochemical detection of basal markers. Am J Surg Pathol. 2010;34: 956-64
- [21] Livasy CA, Karaca G, Nanda R, Tretiakova MS, Olapade OI, Moore DT et al. Phenotypic evaluation of the bal-like subtype of invasive breast carcinoma. *Mod Pathol.* 2006;19:264-71.
- [22] Foulkes WD, Smith IE, Reis-Filho JS. Triple-negative breast cancer. *N Engl J Med*. 2010;363:1938-48.
- [23] Winter J. Morphological and immunophenotypic analysis of basal-like carcinoma of the breast. *Bioscience Horizons*. 2008;19-27.
- [24] Zhou X, Liu Q. Clinicopathological characteristics of Triple-negative breast cancer. Chin J Cancer Res. 2010;22:17-20.

Author(s):

- 1. Dr Chandrika Rao
- 2. Dr Jayaprakash Shetty
- 3. Dr Kishan Prasad HL

Particulars of Contributors:

- Lecturer, Department of Pathology, KS Hegde Medical Academy, Deralakatte, Mangalore-575018, India.
- Professor and Head, Department of Pathology, KS Hegde Medical Academy, Deralaktte, Mangalore – 575018, India.
- Associate Professor, Department of Pathology, KS Hegde Medical Academy, Deralakatte, Mangalore – 575018, India.

Name, Address, E-Mail Id Of The Corresponding Author:

Dr Chandrika Rao,

Department of Pathology, KS Hegde Medical Academy, Deralakatte, Mangalore – 575018, Karnataka, India.

E-mail: chandrika_valal@yahoo.com

Financial or Other Competing Interests: None

Date of Submission: 08 Feb, 2013
Date of Peer Review: 27 Feb, 2013
Date of Acceptance: 14 Apr, 2013
Date of Online Ahead of Print: 28 May, 2013
Date of Publishing: 01 Jul, 2013